

1/4

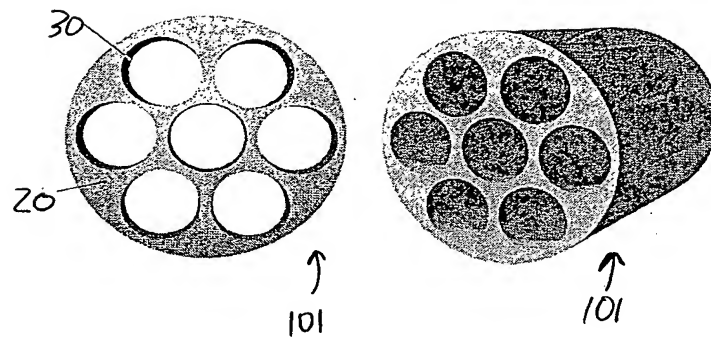

Figure 1A



← 101

Figure 1B

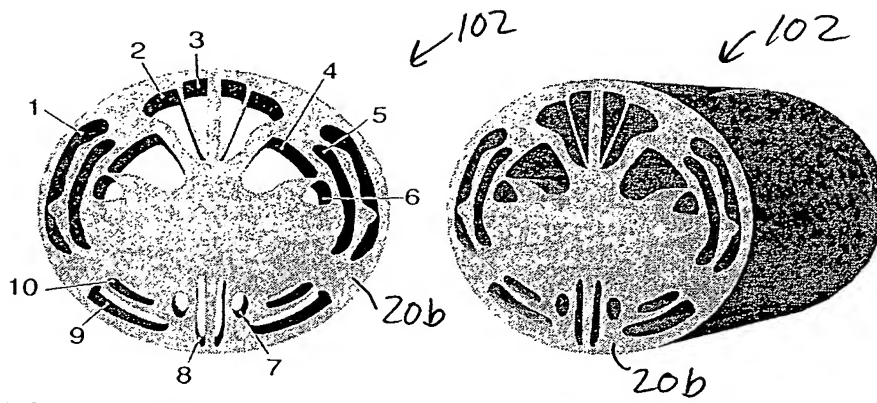

Figure 2

- | | |
|------------------------------|----------------------------------|
| 1. Post. spinocerebellar tr. | 6. Rubrospinal tr. |
| 2. Fasc. cuneatus | 7. Pontine reticulospinal tr. |
| 3. Fasc. gracilis | 8. Ant. corticospinal tr. |
| 4. Lat. corticospinal tr. | 9. Vestibulospinal tr. |
| 5. Spinothalamic tr. | 10. Medullary reticulospinal tr. |

Fig.
3A

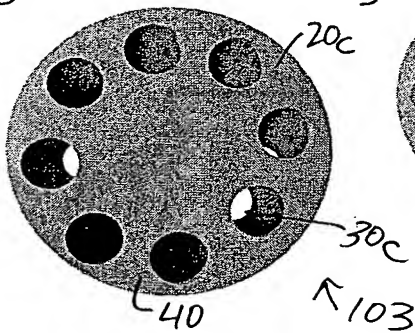

Fig.
3B

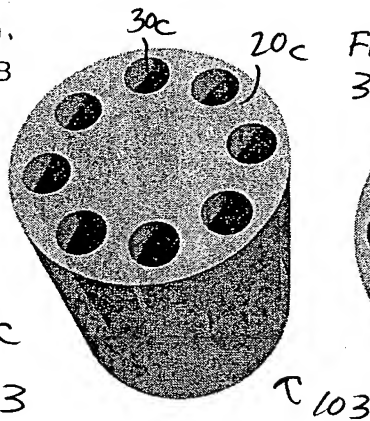

Fig.
3C



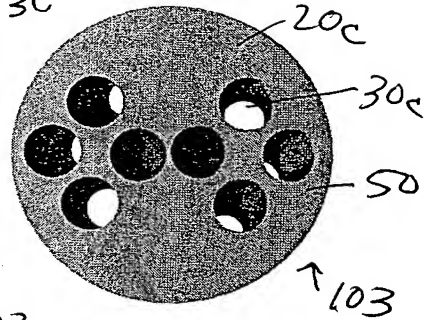

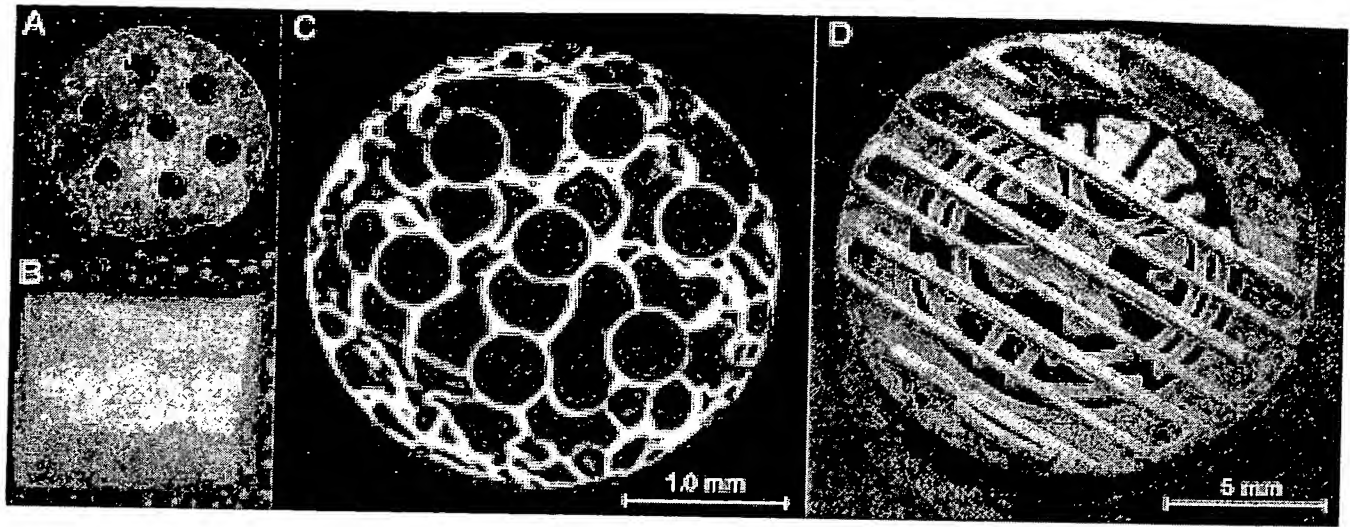

Figure 4

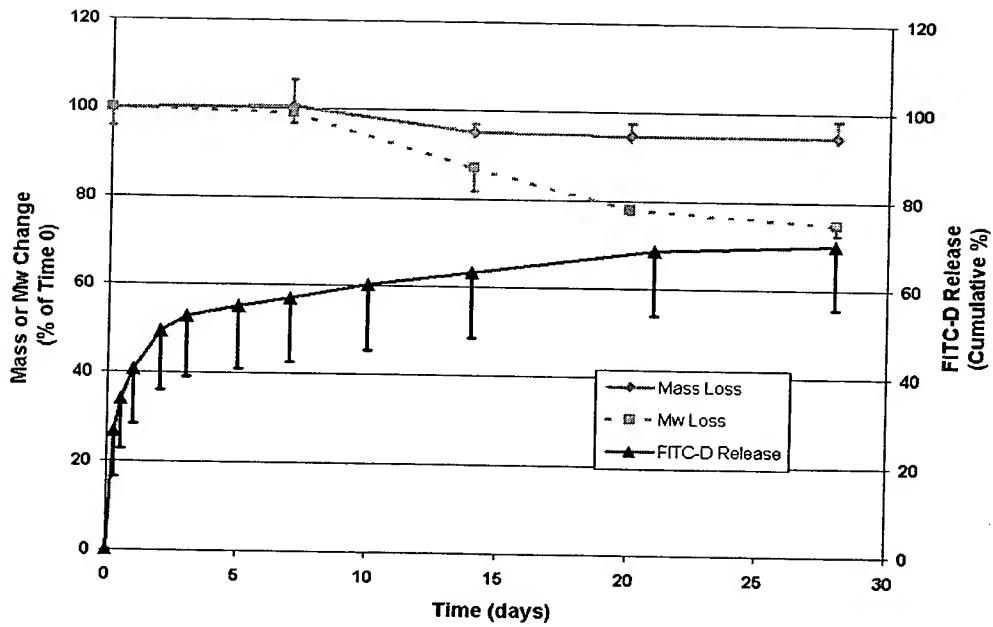

Figure 5

4/4

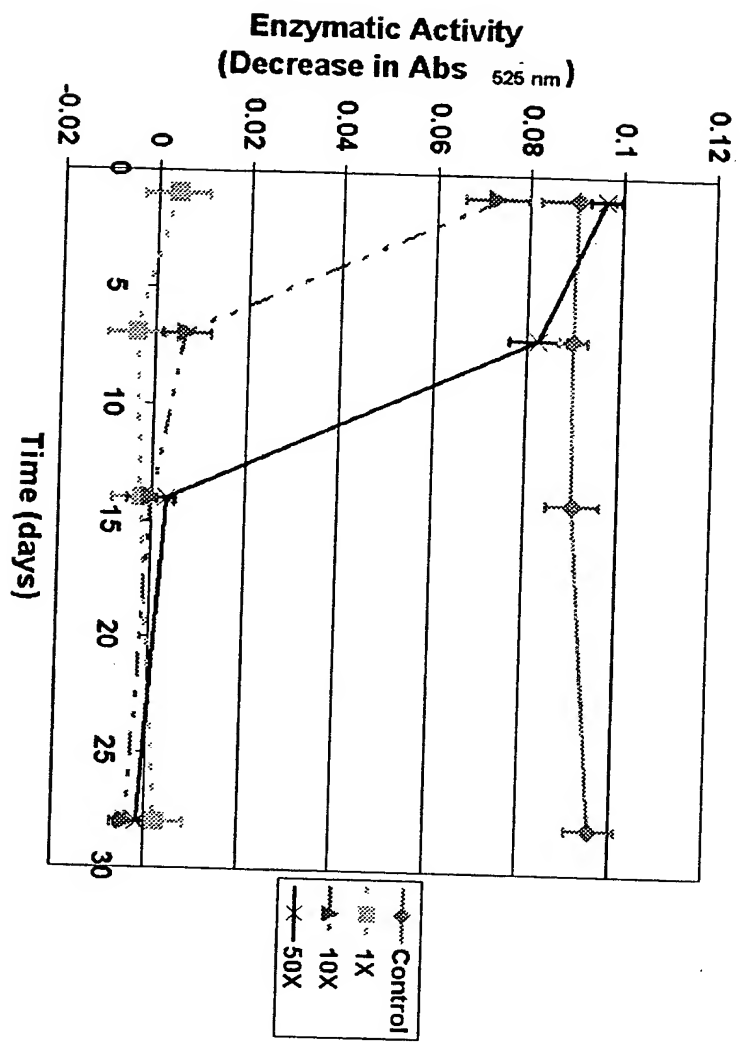

Figure 6